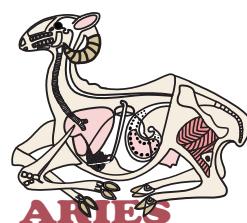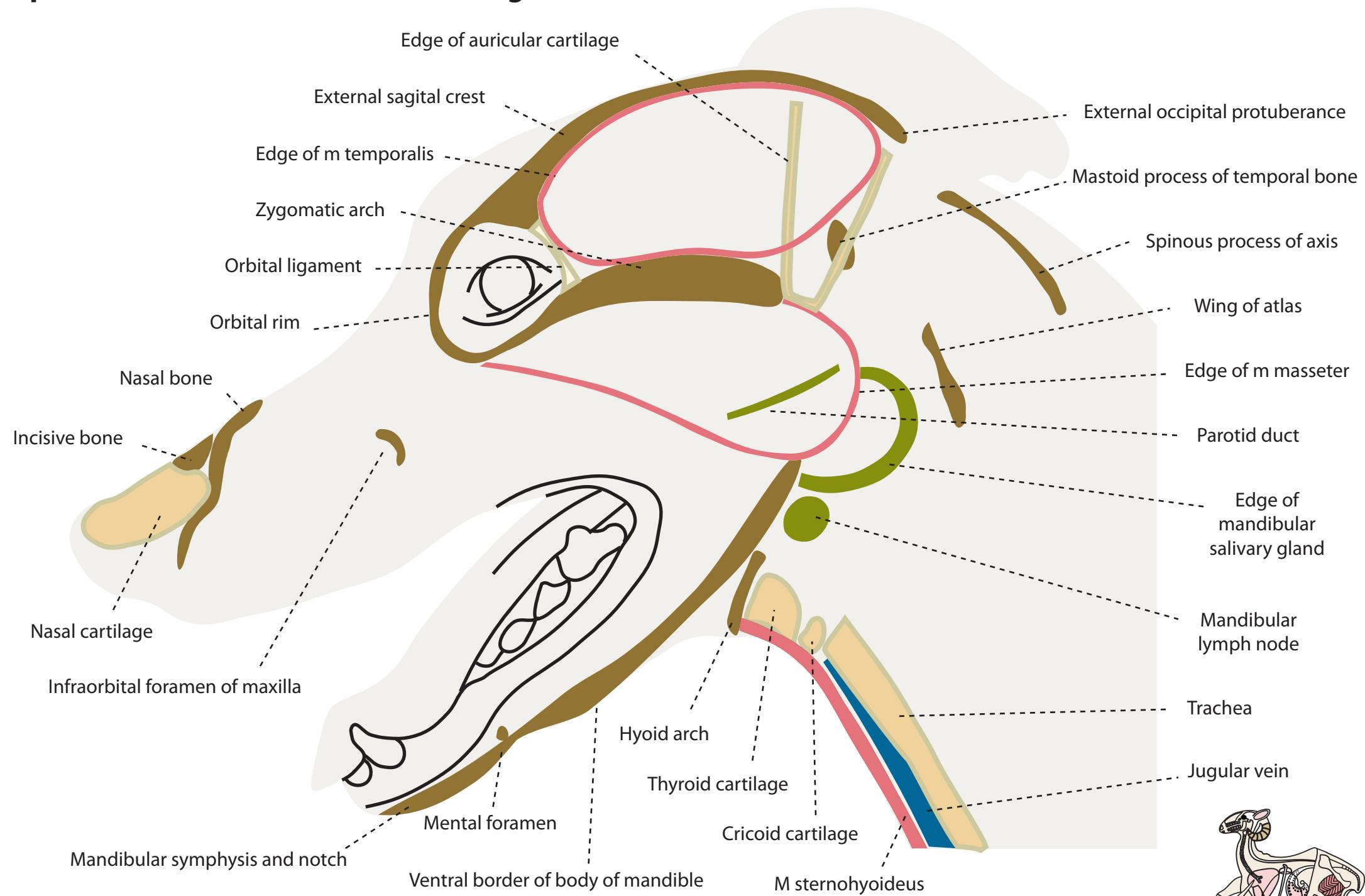# Palpable features of the head of the dog

Edge of auricular cartilage

External sagital crest

Edge of m temporalis

Zygomatic arch

Orbital ligament

Orbital rim

Nasal bone

Incisive bone

Nasal cartilage

Infraorbital foramen of maxilla

Mandibular symphysis and notch

Mental foramen

Ventral border of body of mandible

Hyoid arch

Thyroid cartilage

Cricoid cartilage

M sternohyoideus

External occipital protuberance

Mastoid process of temporal bone

Spinous process of axis

Wing of atlas

Edge of m masseter

Parotid duct

Edge of mandibular salivary gland

Mandibular lymph node

Trachea

Jugular vein

ARIES